14 yo male patient with history of transverse myelitis, neurogenic bowel and bladder, wheelchair bound. Dry on clean intermittent catheterization. Already doing “successful” enemas.







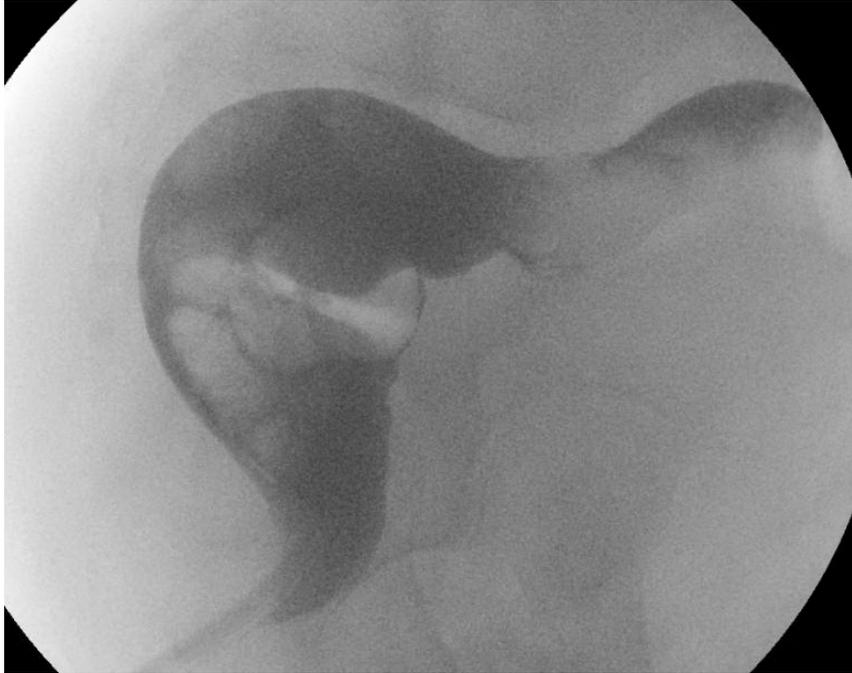

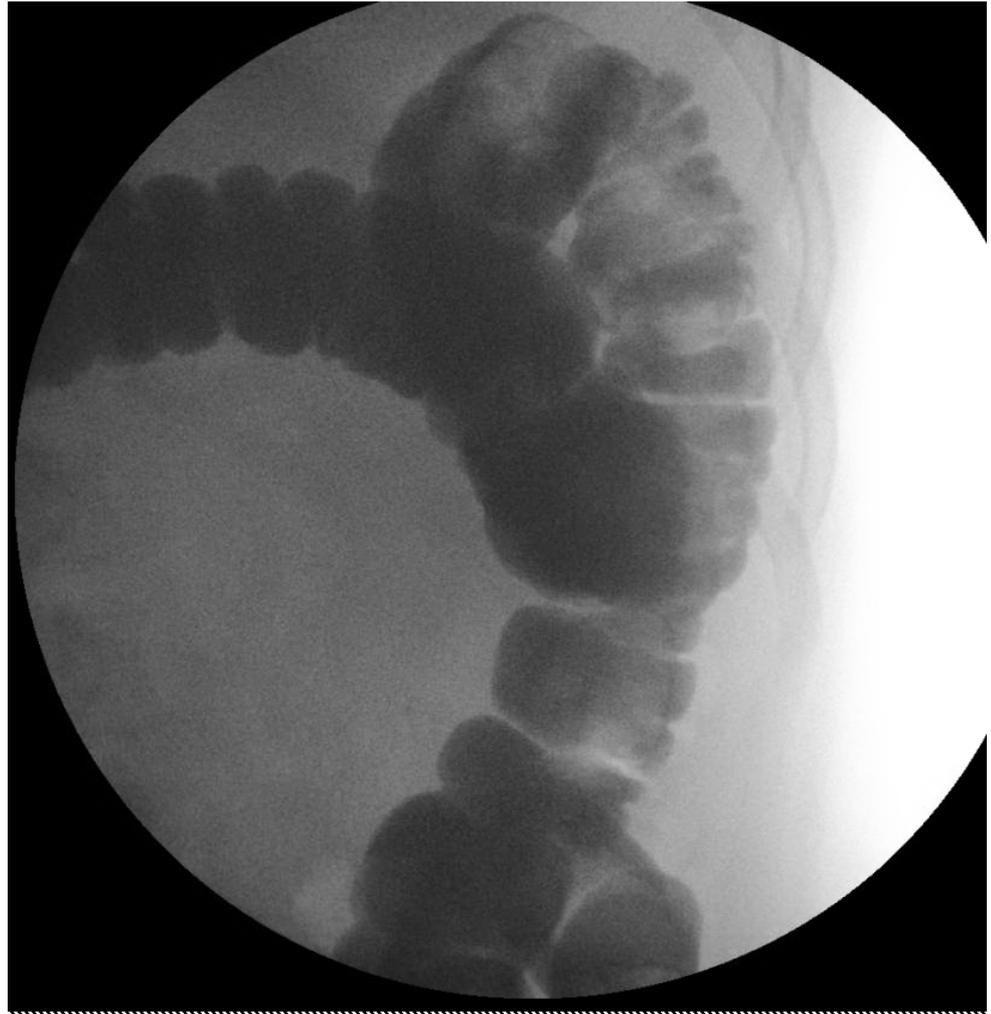

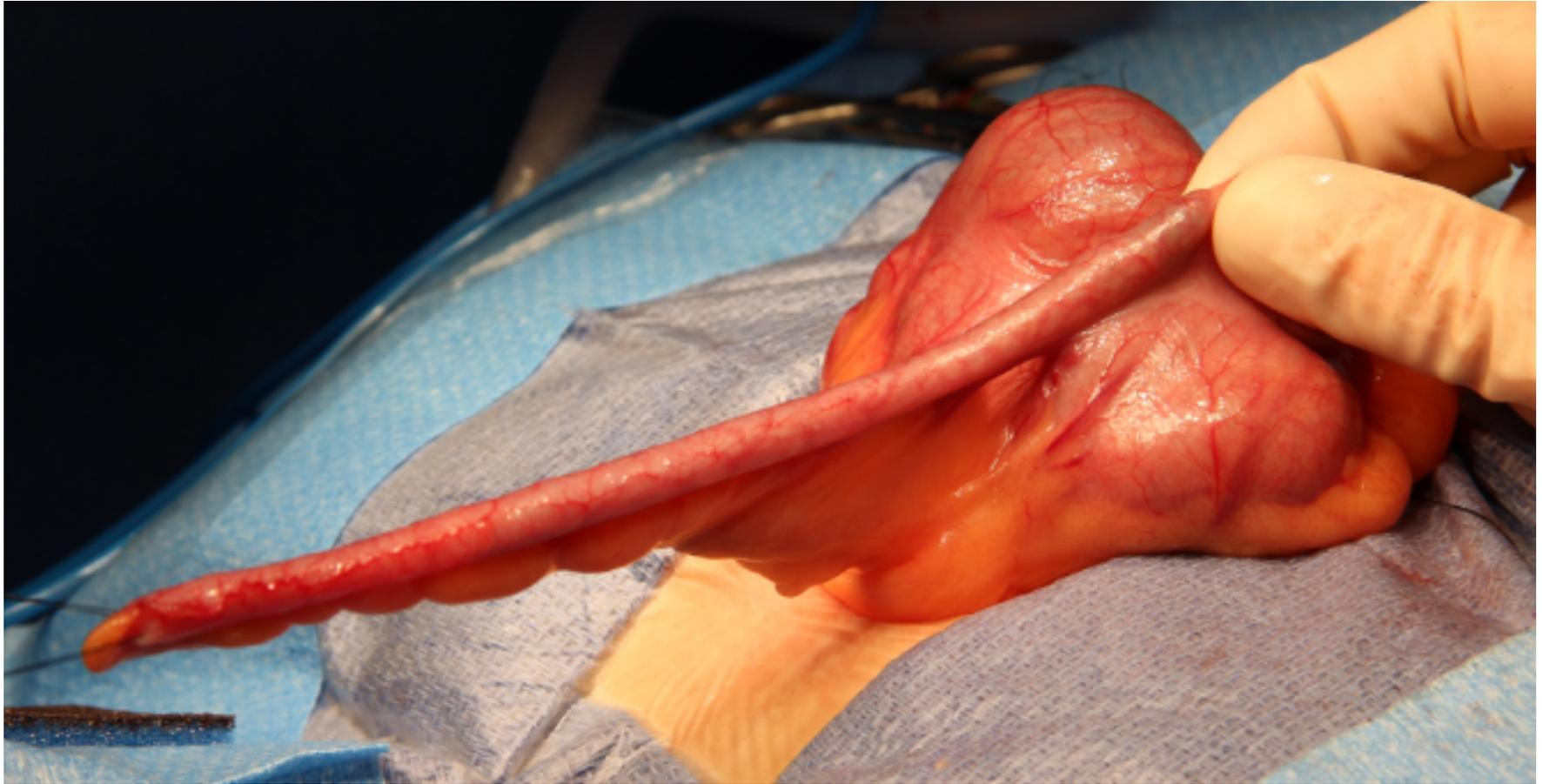

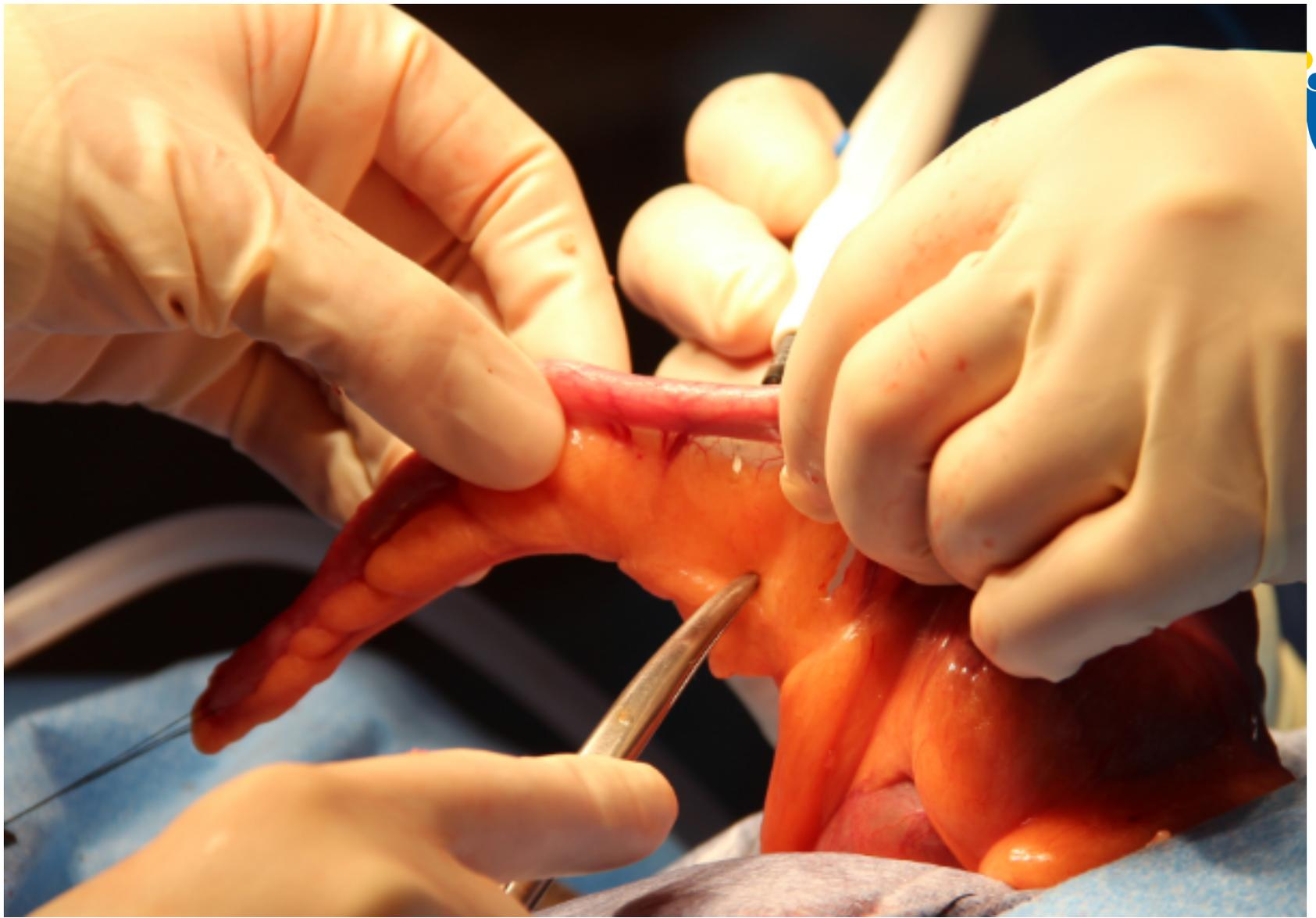

INTERNATIONAL CENTER FOR
**COLORECTAL AND
UROGENITAL CARE**





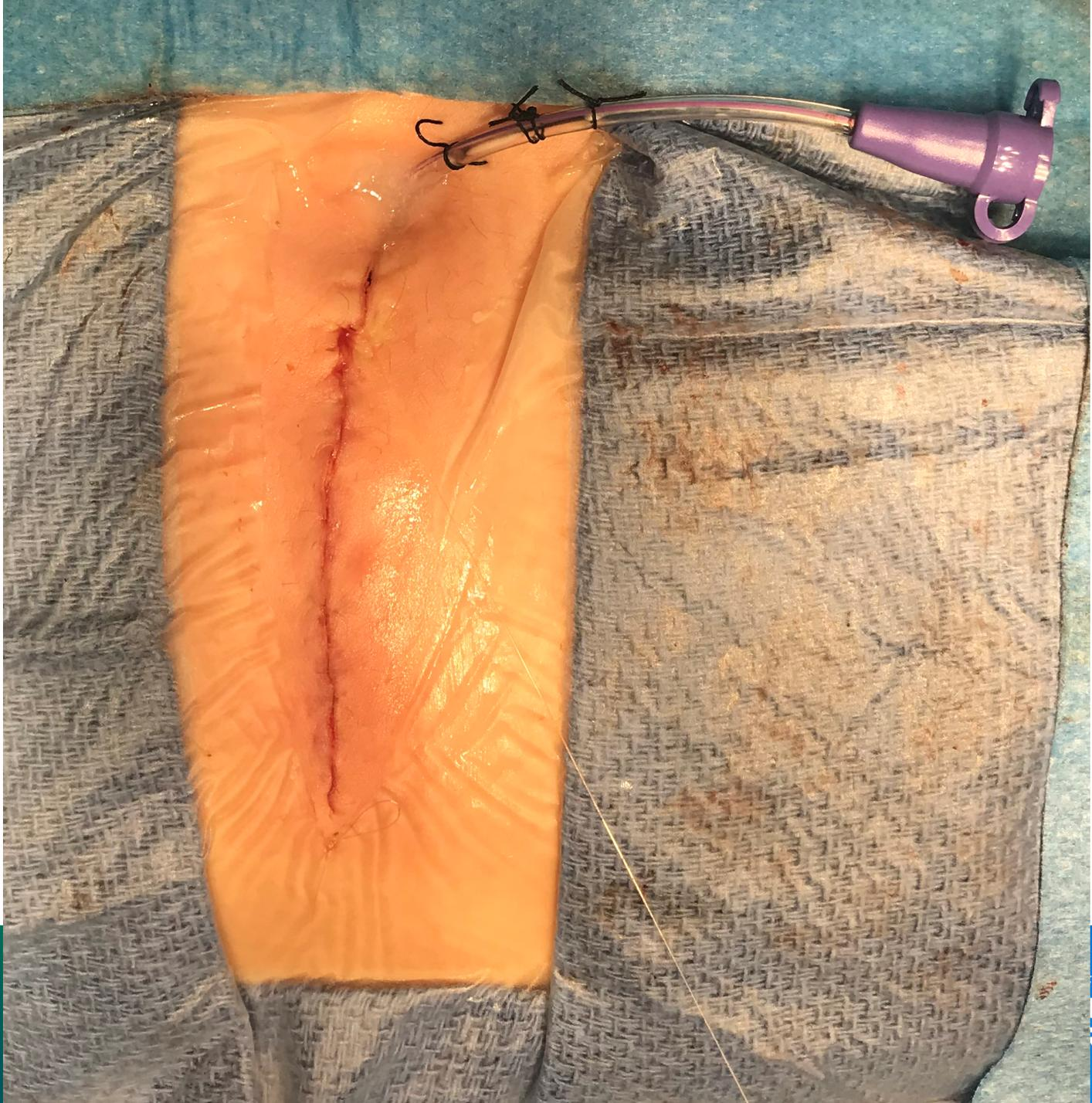

Patient is clean on 500 ml of
normal saline + 50 ml of glycerin
+ 9 ml of castile soap