

# Case # 1





PERÚ

Ministerio  
de Salud



# 3 yo female patient



PERÚ

Ministerio  
de Salud



# History

- Constipation since birth
- Failure to thrive
- No other associated conditions



PERÚ

Ministerio  
de Salud

# Abdominal Pictures





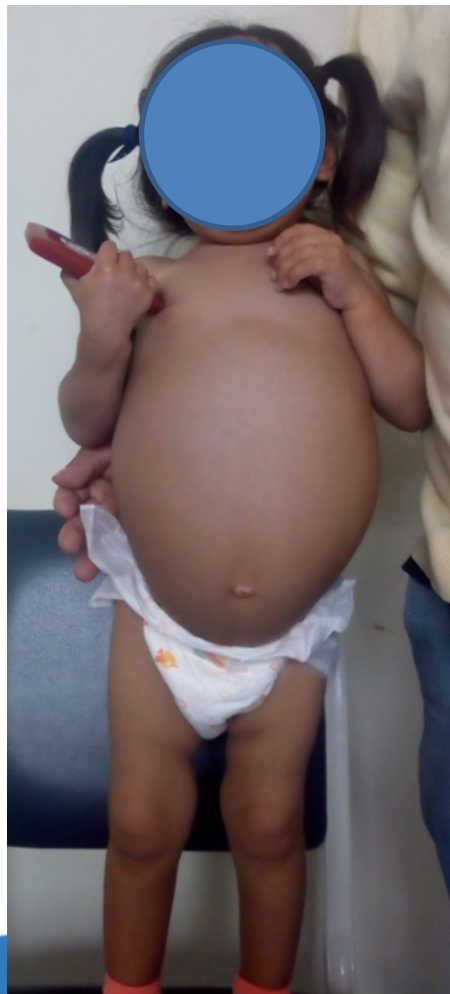

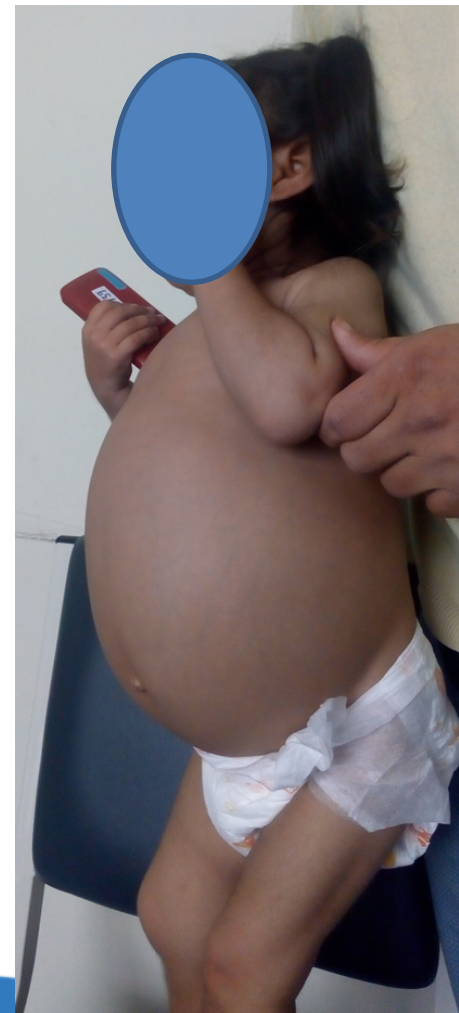

PERÚ Ministerio de Salud



# Abdominal X-ray upon arrival



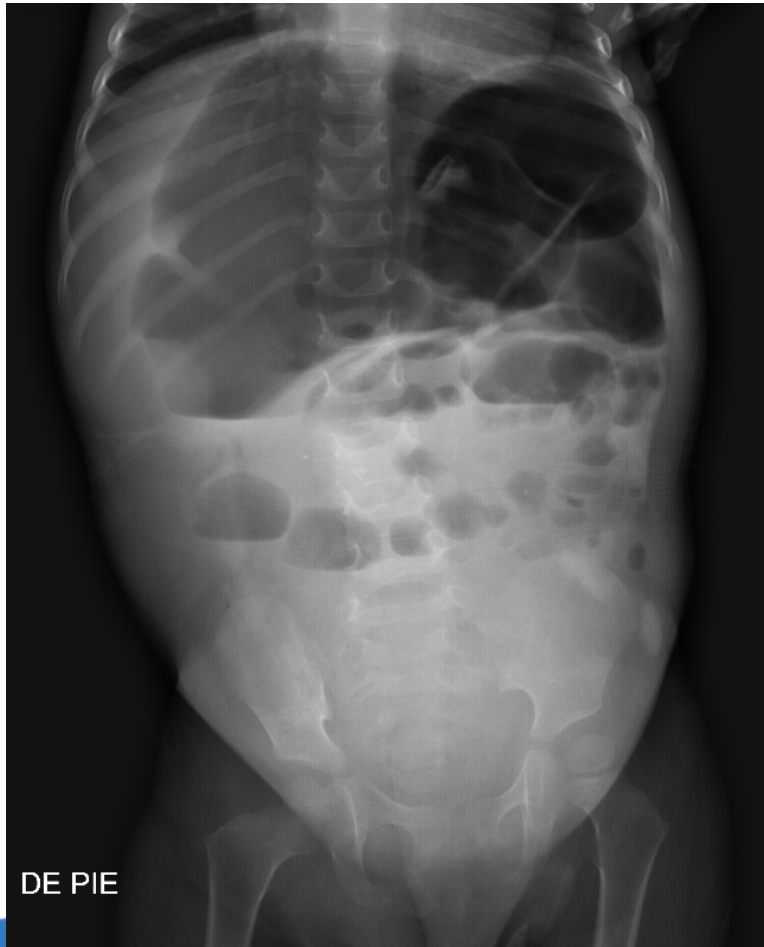

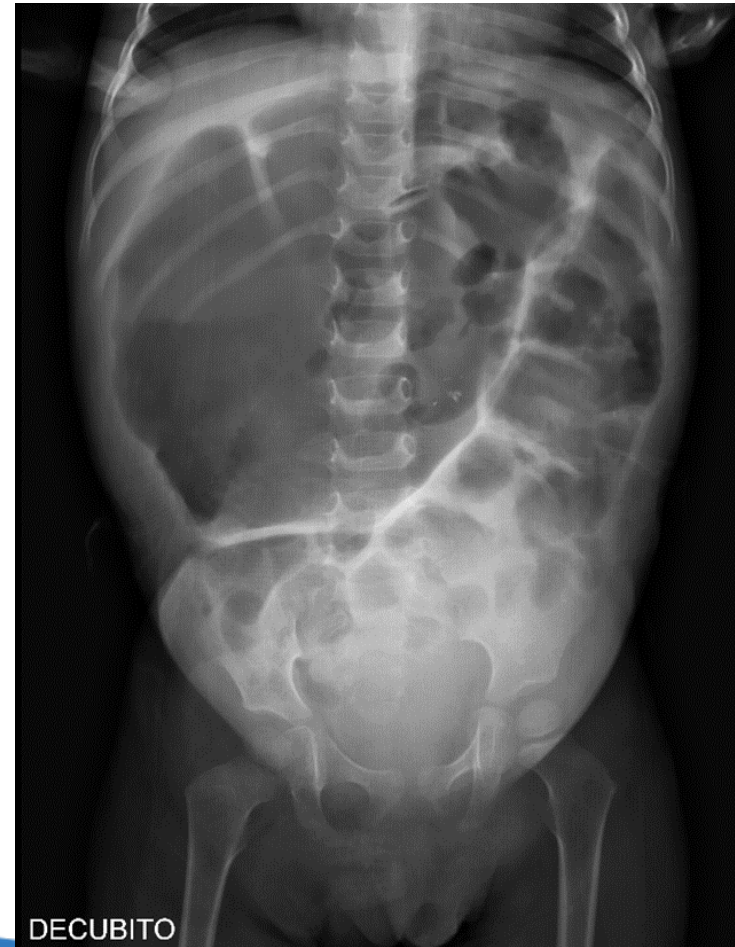

What would you do first (after rectal digital examination)?

1. Contrast enema
2. Rectal irrigation
3. Rectal biopsy
4. I don't know



PERÚ

Ministerio  
de Salud



- Enema was performed for disimpaction





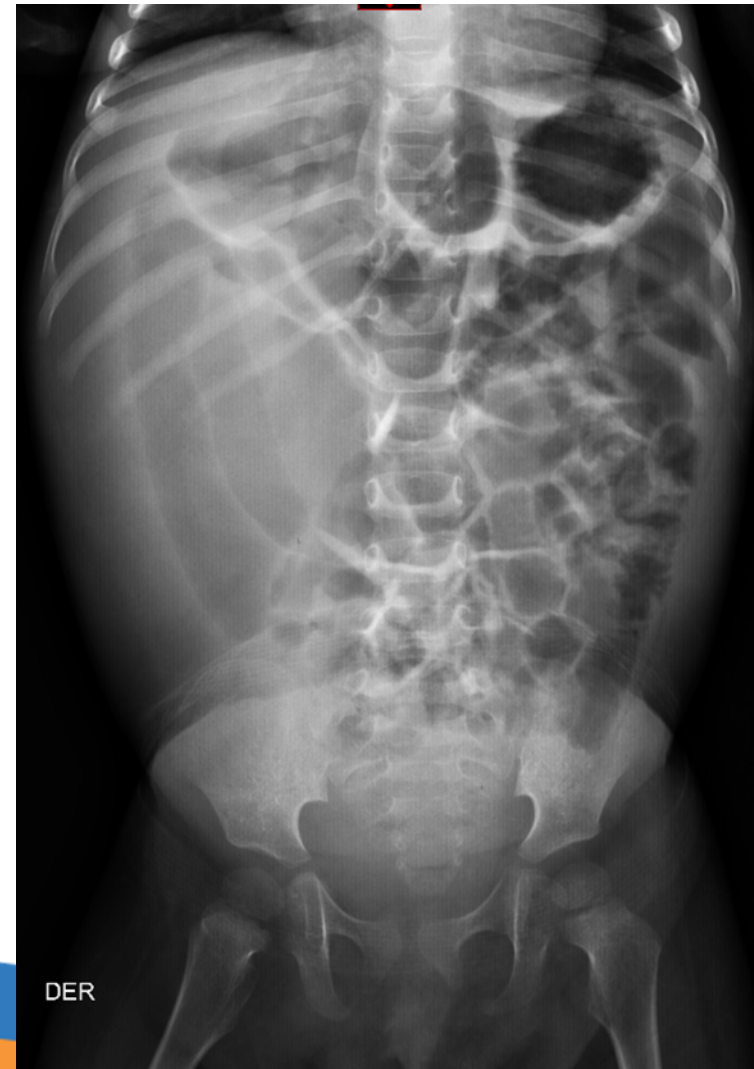

- Examination under anesthesia with rectal biopsy
- Found an anal stenosis (Hegar 12 only)







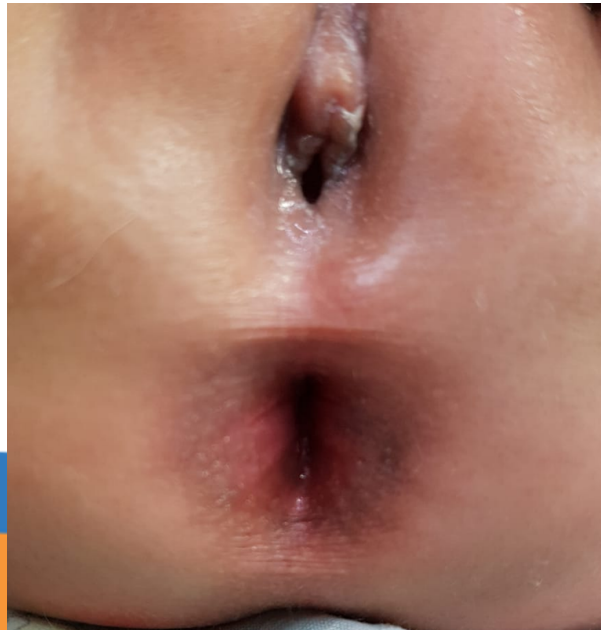

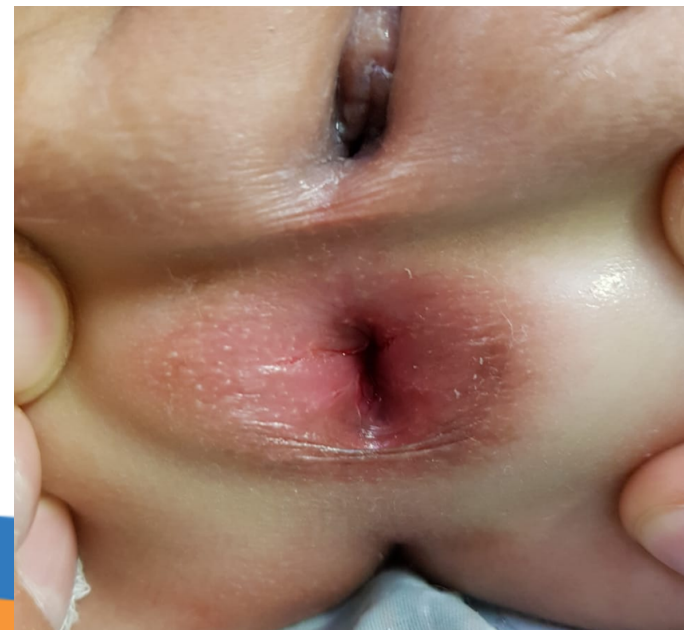

PERÚ

Ministerio  
de Salud



- Contrast enema



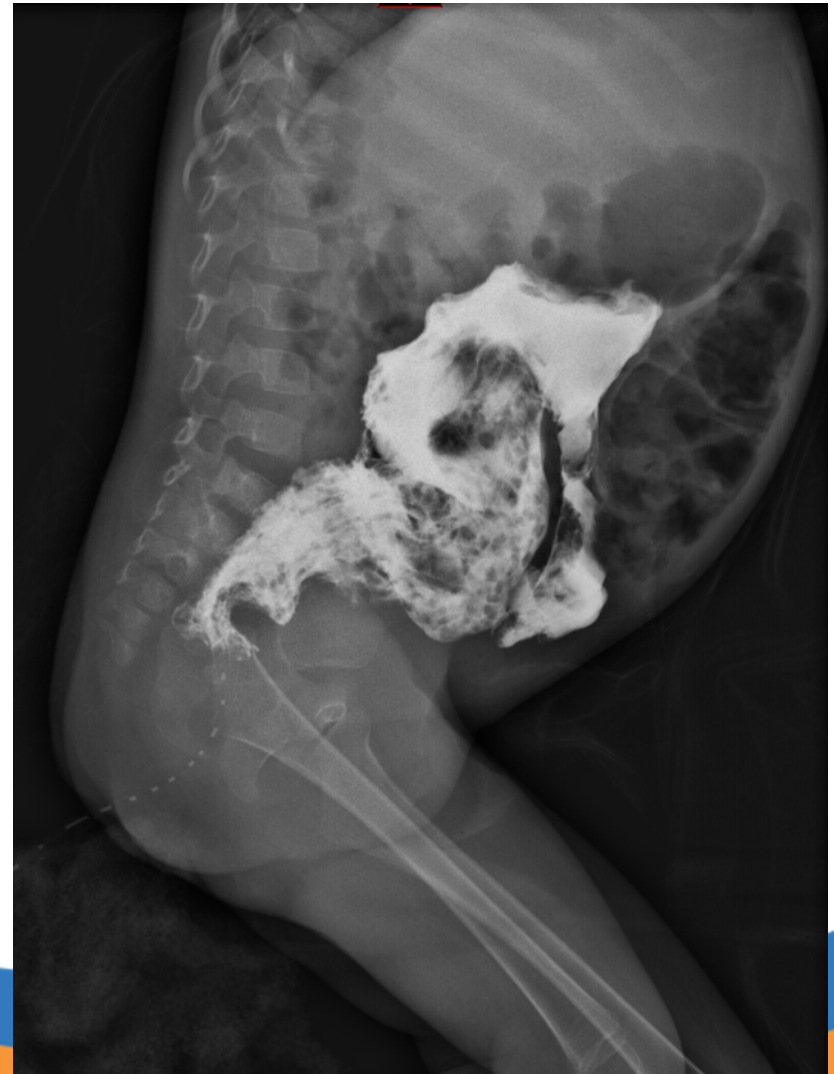

## What would you do next?

1. Constipation Management with laxatives
2. Constipation Management with enemas
3. Pullthrough for Hirschsprung
4. Colostomy
5. MRI
6. I don't know



PERÚ

Ministerio  
de Salud

- MRI – what do you see?



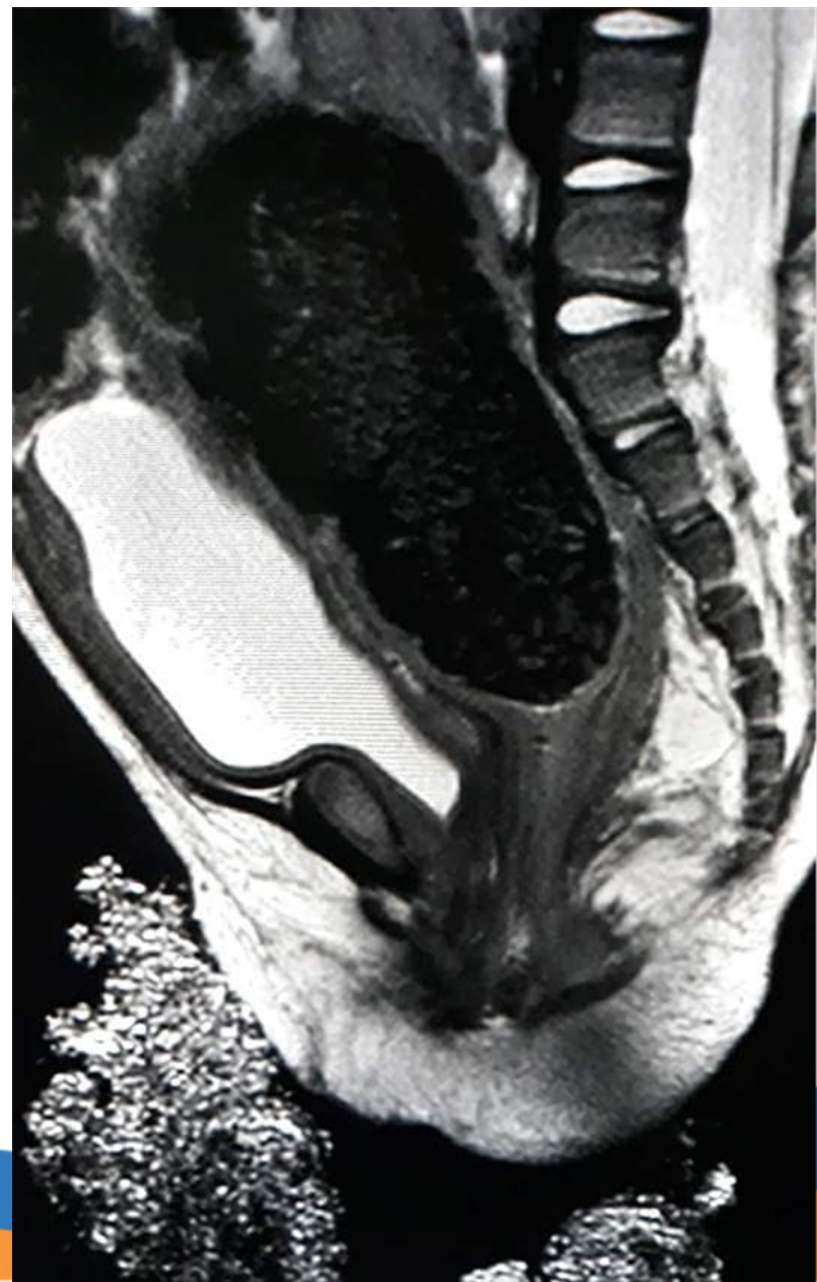

# What do you recommend?

1. Colostomy
2. Primary pullthrough and presacral mass resection
3. Spinal MRI
4. Urology consult