



centro **COLORRECTAL** para **NIÑOS**
CCN México y Latinoamérica

Dra. María Zornoza
Dr. José Alejandro Ruiz

1st Patient



centro **COLORRECTAL** para **NIÑOS**

- Male, 2 years old
- Constipation





What type of anomaly is this?

1. ARM with perianal fístula
2. ARM with perineal fístula
3. It's not an ARM, normal anus
4. Anterior anus
5. I don't know



What studies would you like to order?

1. Abdominal x-ray film
2. Contrast enema
3. Renal ultrasound
4. Voiding Cystourethrogram
5. Spine MRI
6. All of above

1st

Patient



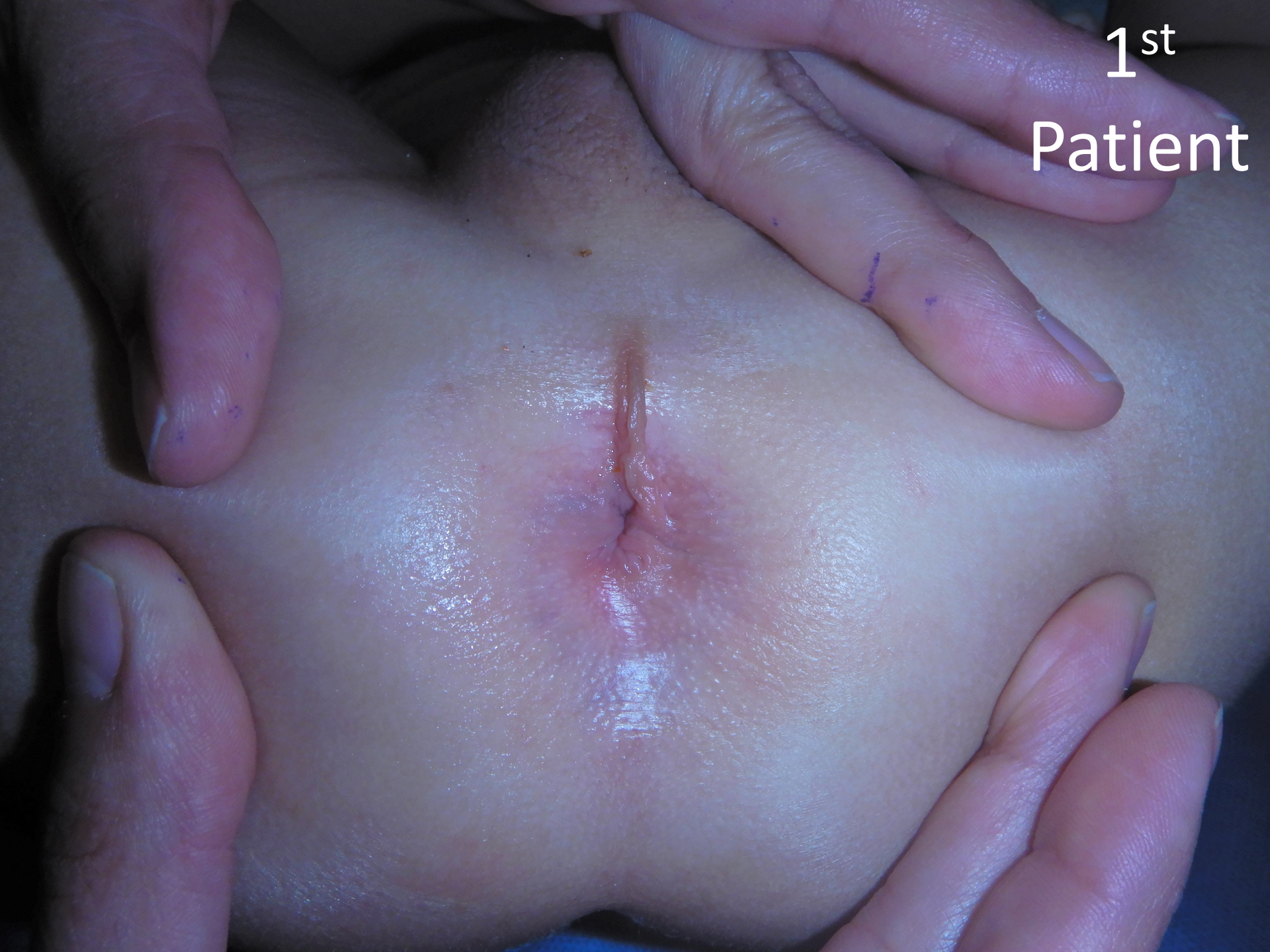

1st
Patient





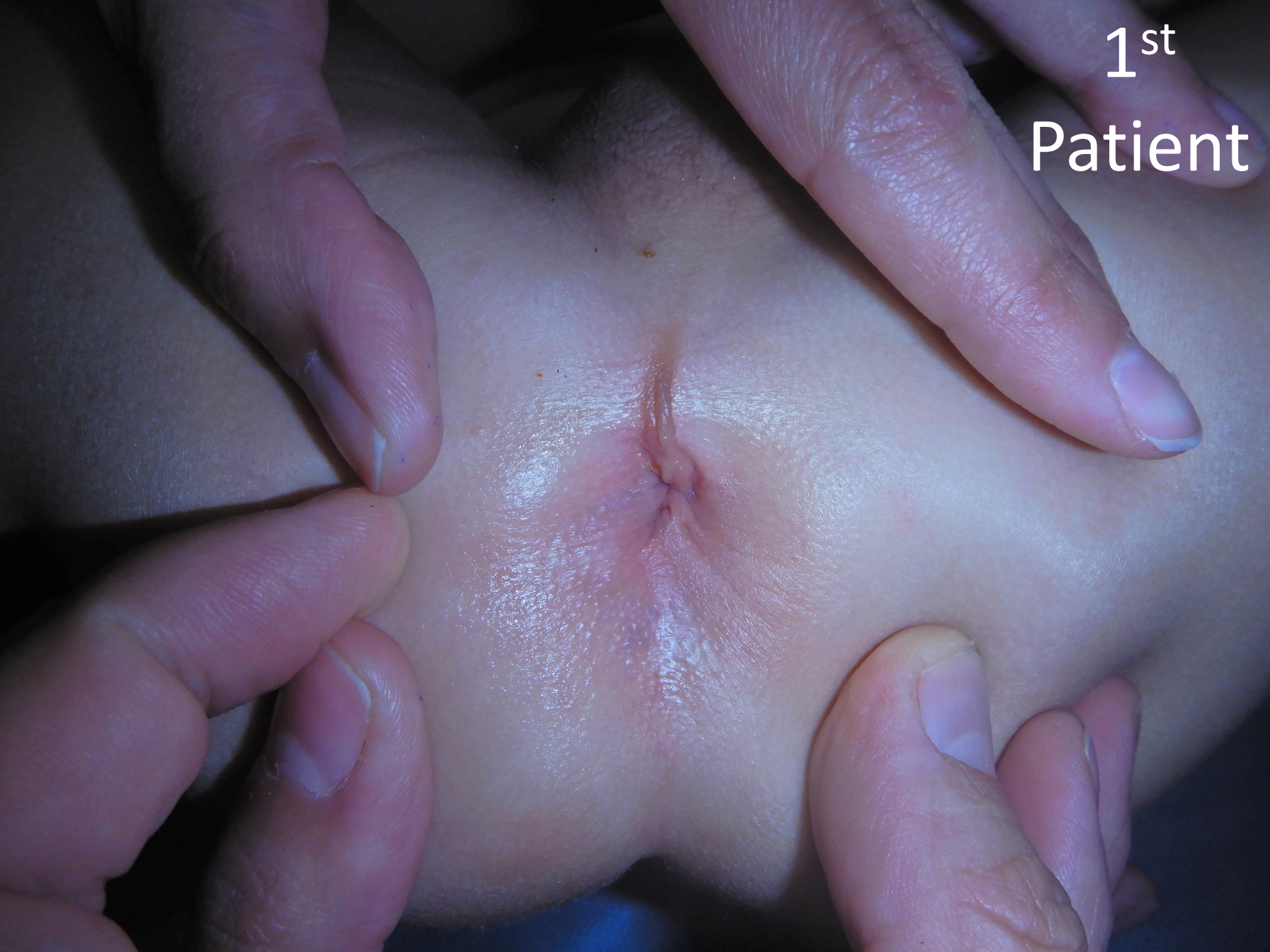

centro **COLORRECTAL** para NIÑOS





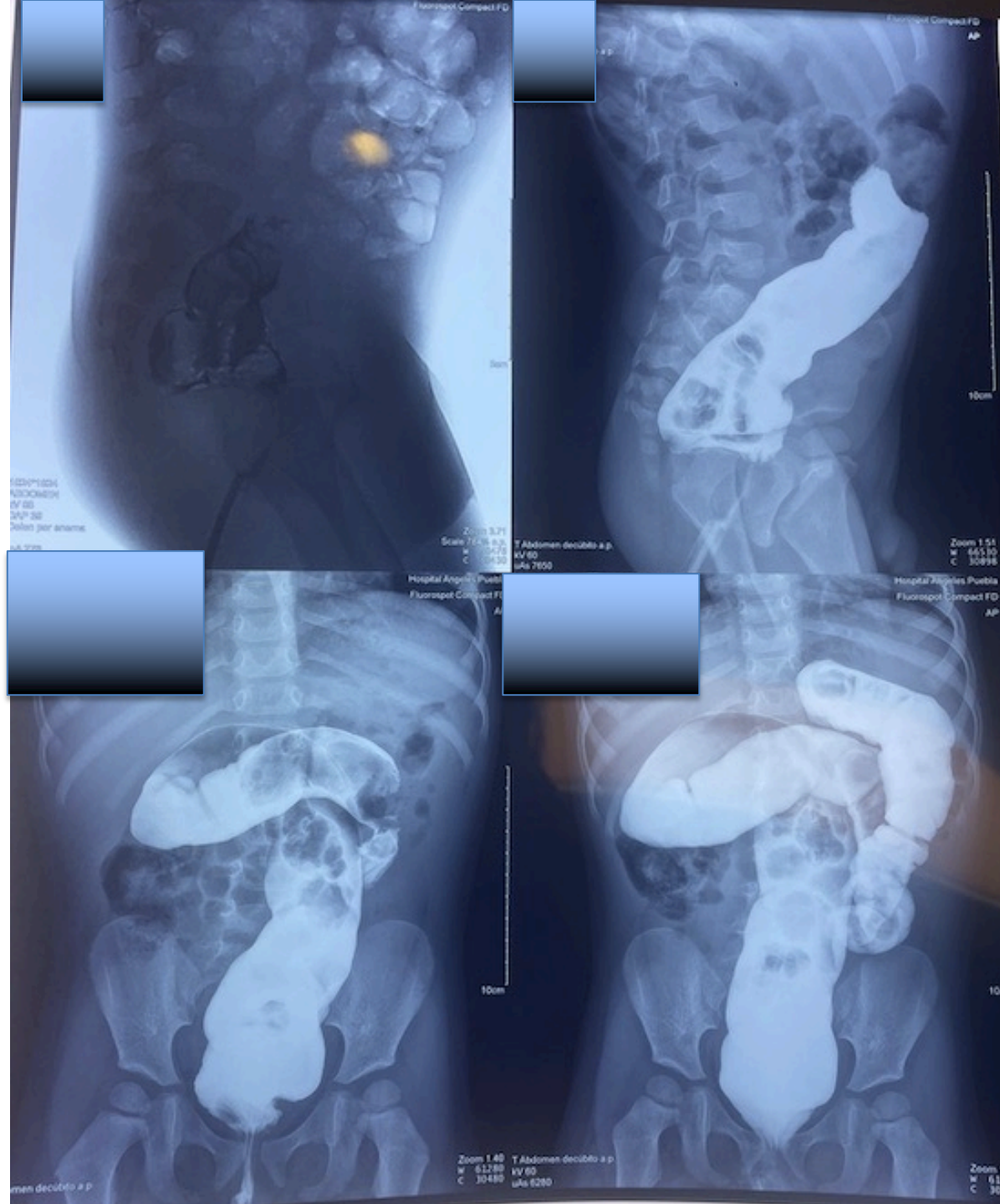

centro **COLORRECTAL** para **NIÑOS**

Treatment

At the moment, no surgery.

Bowel management program

Enema 300-20-10

DOB: 24/08/2019002Y Sex: N Id: 100299292
Time: 17/03/2022 19:5 Tech: GSO Index: 382.

BIPEDESTACION



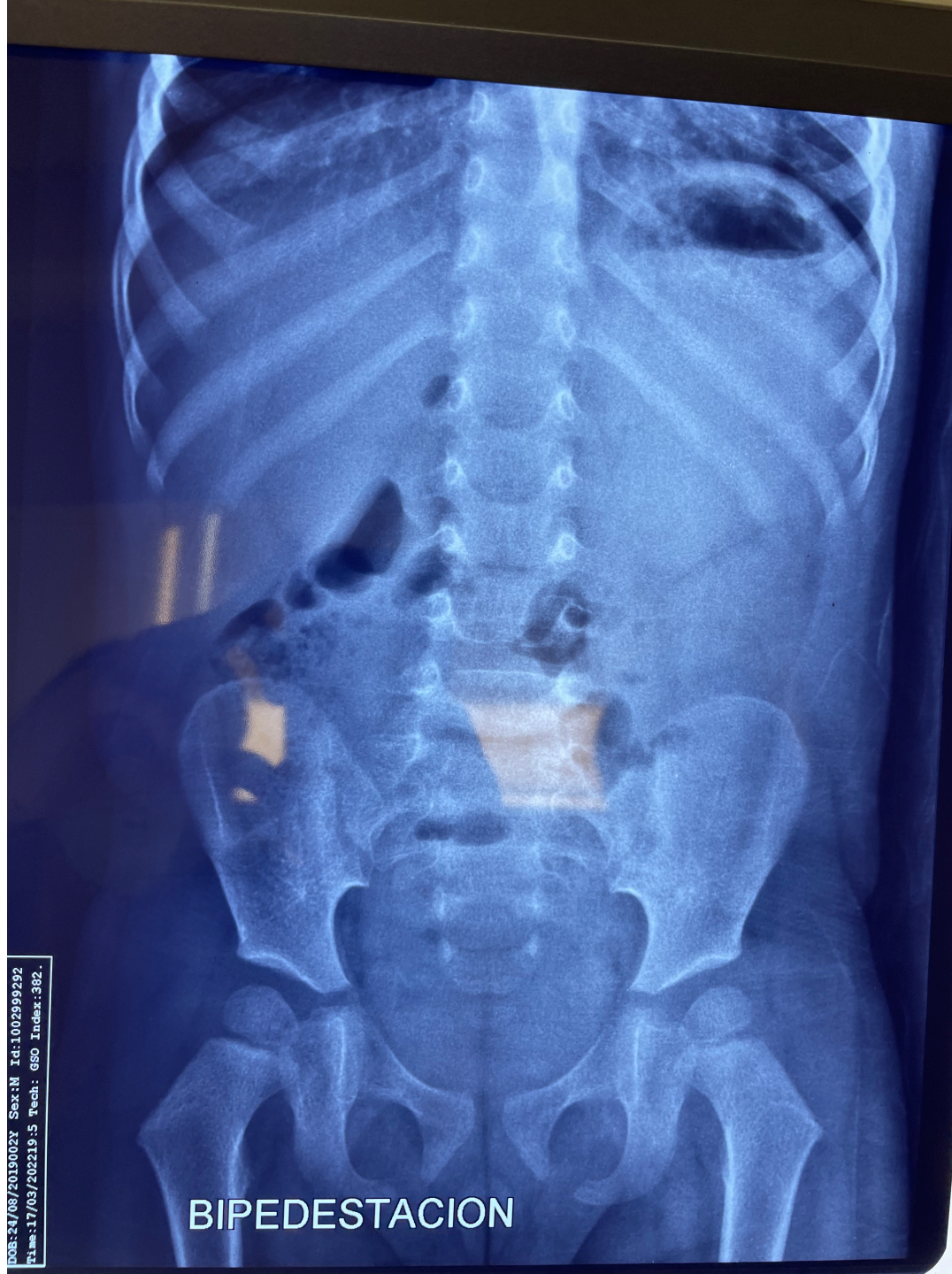

2nd Patient



centro **COLORRECTAL** para **NIÑOS**

- Male, 9 moths old
- Constipation

2nd
Patient





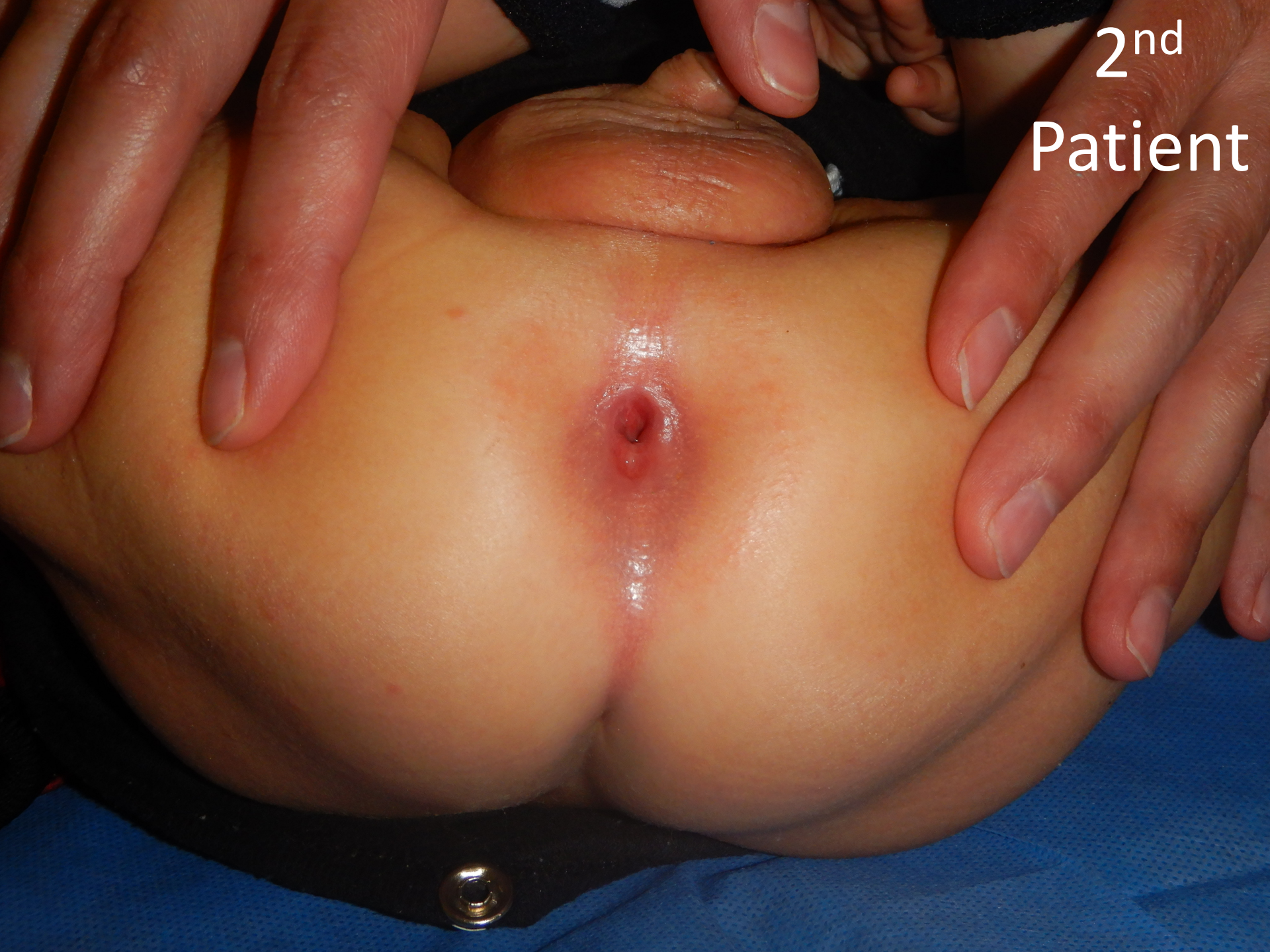



What type of anomaly is this?

1. ARM with perianal fístula
2. ARM with perineal fístula
3. It's not an ARM, normal anus
4. Anterior anus
5. I don't know

2nd

Patient





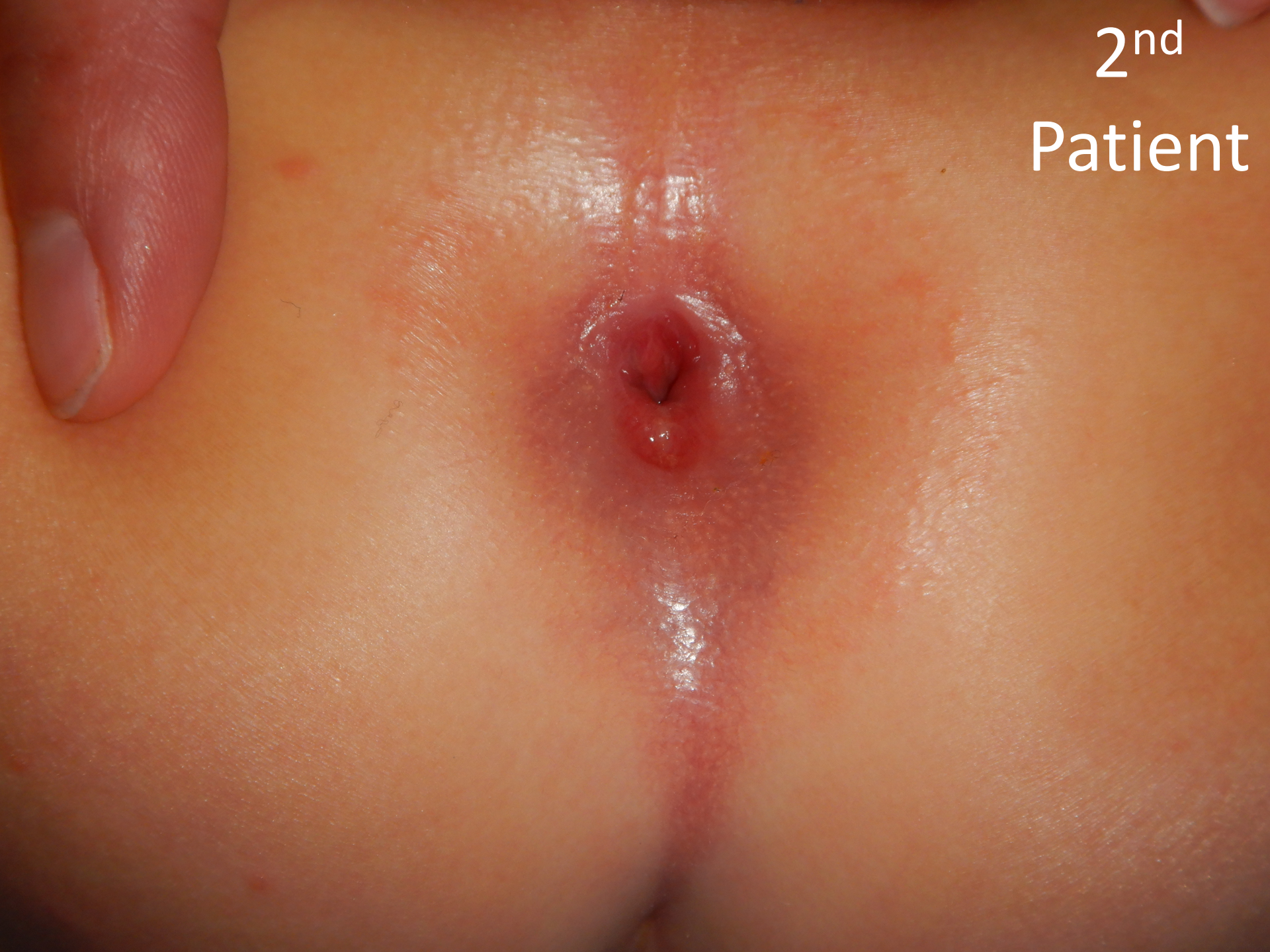

What studies would you like to order?

1. Abdominal x-ray film
2. Contrast enema
3. Renal ultrasound
4. Voiding Cystourethrogram
5. Spine MRI
6. All of above





After, what would you do in both cases?

1. Primary surgery
2. Staged surgery
3. No surgery, only BMP



centro **COLORRECTAL** para **NIÑOS**

Thank you