



#### Late Presentation of Enterocutaneous Fistula

Supangat, Pediatric Surgeon Henggar Allest Pratama, Emergency Doctor

> dr. Soebandi General Hospital Faculty Of Medicine University of Jember East Java, Indonesia

# Background

- 1-day-old male baby, born by caesarean section to a gravida 2 para 1 abortus 0, at 39 gestational weeks, 2,550 grams, was taken to Emergency Department at Soebandi Hospital.
- No anal opening was present, no fistula identified at first impression





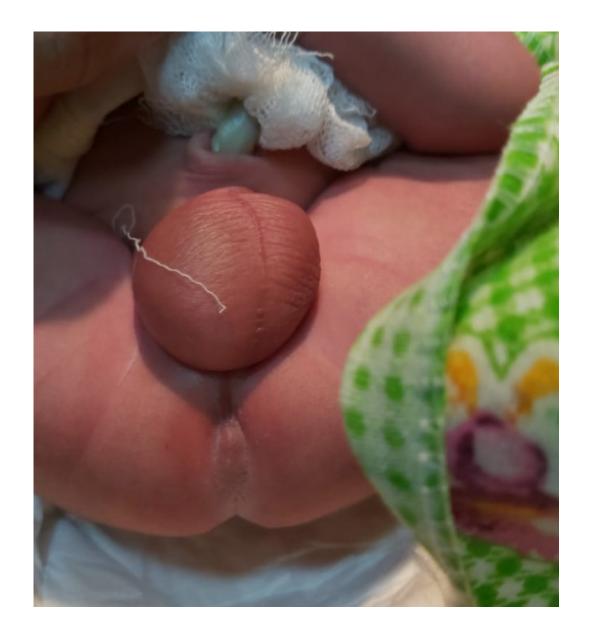

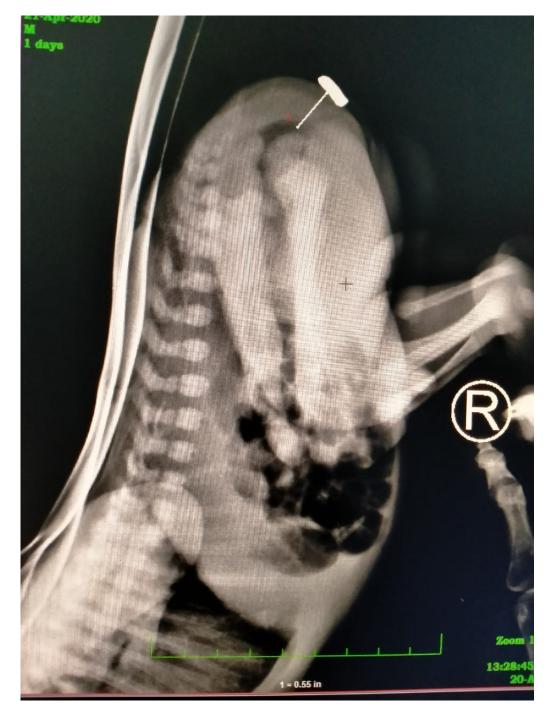

The distance between anal hole and distal atresia was 0.55 inch (1.4 cm)

#### **Treatment**

- NPO
- Orogastric tube decompression
- Fluid resuscitation
- Colostomy opening

### **Finding**

 Two days after Colostomy, we found an enterocutaneous fistula present with meconium





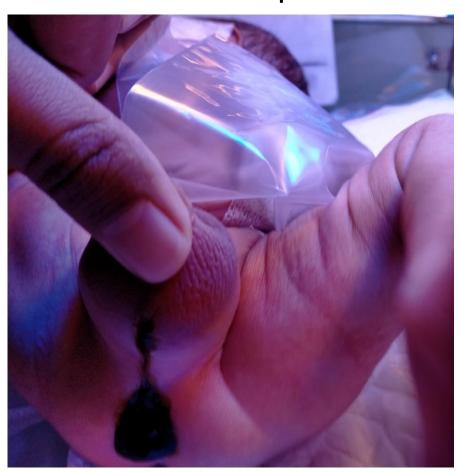

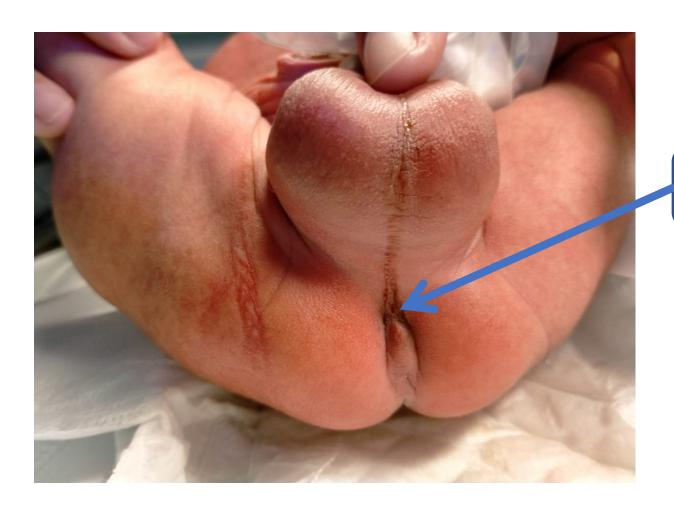

Fistula right site

### Result

 Patient could perform defecation from anus adequately with minimal production of stoma and no postoperative complication.

#### **Discussion**

- Have you found a late presentation of enterocutaneous fistula before?
- Should we have waited for colostomy opening in a case of anorectal malformation? If yes, until when should we have waited?
- How to predict the distance between distal rectum and anal impression? Sometimes the prediction of X-ray is not accurate.

## **Thank You**